

Case Report

p.ARG142Ter Variant Causing IFT52 Gene Mutation Resulting in Asphyxiating Thoracic Dystrophy (Juene Syndrome) — A Rare Case Report

AC Mammen¹, Binukuttan PV², Reni G Varghese³, Salini Sasidharan⁴

Asphyxiating Thoracic Dystrophy or Juene syndrome is a rare condition of congenital dwarfism. Incidence is 1 per 100000-130000 live births¹. A term neonate born in our hospital had respiratory distress soon after birth. On examination, the baby had polydactyly on all four limbs and small bell-shaped thorax. X-ray revealed small metacarpals, short ribs, short iliac bones acetabular spurs. Mutation analysis revealed mutation in the gene coding IFT52 in Exon 6 with pArg142Ter as variant. Since this variant is reported less in literature, we report this case.

[J Indian Med Assoc 2022; 120(9): 51-2]

Key words : Juene syndrome, pArg142Ter, Asphyxiating thoracic dystrophy, Skeletal anomalies.

Juene syndrome, asphyxiating thoracic dystrophy is an uncommon autosomal recessive condition with a frequency of 1 in every 100000-130000 live births¹. It has got variable seriousness and different musculoskeletal indications. It is an uncommon short rib skeletal dysplasia described by short limbed dwarfism, small narrow bell-shaped thorax, varying degrees of rhizomelic brachymelia, micromelia, polydactyly of hands and feet, pelvic peculiarities, renal abnormalities with an extensive neonatal mortality because of respiratory distress. Renal, Hepatic, Pancreatic and Visual complications may happen in later life. Radiological confirmation is needed. Prognosis of the disease depends on the seriousness of the chest deformities and the greater part of the patients are lost in the principal year in view of respiratory issues. We present a newborn, born in our NICU with milder form of Juene Syndrome (IFT52 gene mutation, exon6, pArg142Ter variant) and report this case because of its rarity.

CASE REPORT

A first order full term male baby born by LSCS to a primigravida non-consanguineous married couple, developed respiratory distress soon after birth. The baby had skeletal abnormalities. Weight of the baby was 2.6 kg, length being 43cm, head circumference being 36cm with chest circumference of 33cm. The neonate had typical bell-shaped thorax, bilateral short upper limb and polydactyly. X-ray revealed typical finding of horizontal short ribs, enlarged costochondral junction, small and

Editor's Comment :

- Asphyxiating thoracic dystrophy is a rare cause of congenital dwarfism.
- Index of suspicion should be there in case of babies born with bell shaped thorax, small limbs and polydactyly.

horizontal clavicles. The newborn required CPAP support for 5 days due to respiratory distress.

After 5 days, when the respiratory distress came down patient was shifted to headbox. Septic screen was negative. Feeds were gradually increased as per tolerance and keeping a check on the respiratory rate. Once full feeds were achieved patient was shifted to mother side. Baby was not able to feed directly from the breast because of respiratory distress, so baby was fed by paladary feeds. Blood was collected and sent for gene analysis (Fig 1&2).

USG revealed mild hepatic fibrosis with normal liver function test. Eye examination revealed mild retinal degenerative changes. Patient was discharged and was asked to follow-up in the Neonatology OPD with gene analysis report.

DISCUSSION

Juene Syndrome otherwise called asphyxiating thoracic dystrophy is an uncommon autosomal disorder. Different studies have demonstrated that the locus on12p,15q13 chromosome is responsible for this syndrome⁴. The molecular basis of this condition has been elucidated showing inclusion of the IFT80(3q25.33), DYNC2H1(11q22.3), WDR19(4p14) and TTC21B (2q24.3) genes each encoding an intraflagellar transport protein which affirms that Juene disorder has a place with ciliopathies group. Mutations in different genes may also be implicated in the disorder and still remains unidentified. Exome sequencing recognizes DYNC2H1 transformations as a typical reason for Asphyxiating Thoracic Dystrophy (Juene Syndrome) without major polydactyly renal or retinal involvement. It is because of

Department of Paediatrics and Neonatology, Sanjivani Multispeciality Hospital, Changanur, Kerala 689121

¹MD (Paediatrics), DAA (CMC Vellore), Fellowship in Neonatology (London, UK), Consultant and Corresponding Author

²MD (Paediatrics), Consultant

³DCH), Consultant

⁴MD, Fellowship in Neonatology (IAP), Consultant

Received on : 12/04/2021

Accepted on : 27/04/2021

the dysfunction of interflagellar transport or primary ciliary dysfunction. It is named one of the 6 Short Rib Polydactyly Condition (SRPS) disorders⁵. The principle clinical features are dwarfism with short ribs, short appendages, polydactyly of hands and feet and classical radiographic changes in the ribs (small bell-shaped thorax) and pelvis (short iliac bones with acetabular spurs)¹ with retinal degeneration. Lung hypoplasia probably because of limited thoracic cage causes alveolar hypoventilation and around 60-70% of the patients of Jeune condition die from respiratory failure in early life. Chronic renal failure can happen in survivors. Other skeletal dysplasia which are close differentials are achondrogenesis, achondroplasia, osteogenesis imperfecta, thanatrophic dwarfism, hypophosphatasia. Pre-birth Ultrasonography can help in conclusion.

CONCLUSION

Jeune syndrome although a rarity should be kept in mind on seeing a baby with polydactyly, narrow chest wall, mesomelia etc. We report this case because the gene analysis revealed IFT52 gene mutation at Exon 6 with pArg142Ter as variant which is less reported in the literature.

REFERENCES

- 1 Verma A, Gurudatta HS — Jeune syndrome. *Indian Pediatr* 2004; **41**: 954-5.
- 2 Murotsuki, Nishizawa H, Udagawa Y — Ultrasonic diagnosis of fetal bone and small parts. *Donald School J Ultrasound Obstet Gynecol* 2011; **5(1)**: 45-55.
- 3 Morgan NV, Bacchelli C, Gissen P, Morton J, Ferrero GB, Silengo M, *et al* — A locus for asphyxiating thoracic dystrophy, ATD, maps to chromosome 15q13. *J Med Genet* 2003; **40**: 431-5.
- 4 Beales PL, Bland E, Tobin JL, Bacchelli C, Tüysüz B, Hill J, *et al* — IFT80, which encodes a conserved intraflagellar transport protein, is mutated in Jeune asphyxiating thoracic dystrophy. *Nat Genet* 2007; **39**: 727-9.
- 5 Casteels I, Demandt E, Leguis E — Visual loss as the presenting sign of Jeune syndrome. *Europ J Pediatr Neurol* 2000; **4**: 243-7.
- 6 Twining P, McHugo JM, Pilling DW — Textbook of foetal abnormalities. In: Twining P, McHugo JM, Pilling DW, eds. A Book. 1st ed. Edinburgh: Churchill Livingstone; 2000: 254-55.



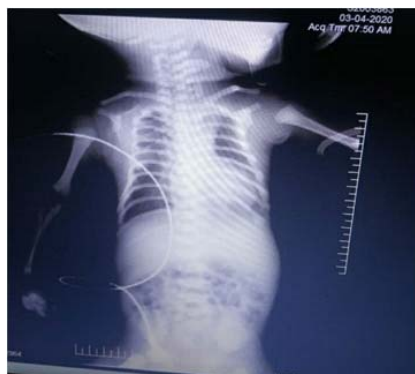

Fig 1 — Bell shaped thorax with short upper limb



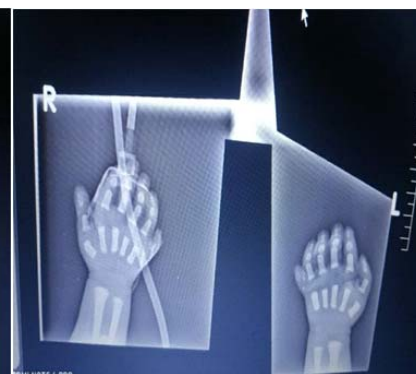

Fig 2 — Polydactyly

- 7 Das Bibhuti B, Nagaraj A, Fayemi A, Rajegowda Benemanahalli K, Giampietro Philip F — Foetal thoracic measurements in prenatal ultrasonography of Jeune syndrome. *Indian J Pediatr* 2002; **69**: 101-3.
- 8 Callen PW — Prenatal ultrasonography. In: Callen PW, eds. *Ultrasonography in Obstetrics and Gynaecology*. 4th ed. Philadelphia: WB Saunders; 2000.
- 9 Chen CP, Lin SP, Liu FF, Jan SW, Lin SY, Lan CC — Prenatal diagnosis of asphyxiating thoracic dysplasia (Jeune syndrome). *Am J Perinatol* 1996; **13**: 495-8.

If you want to send your queries and receive the response on any subject from JIMA, please use the E-mail or Mobile facility.

Know Your JIMA

Website : <https://onlinejima.com>
For Reception : **Mobile** : +919477493033
For Editorial : jima1930@rediffmail.com
Mobile : +919477493027
For Circulation : jimacir@gmail.com
Mobile : +919477493037
For Marketing : jimamkt@gmail.com
Mobile : +919477493036
For Accounts : journalaccts@gmail.com
Mobile : +919432211112
For Guideline : <https://onlinejima.com>

Disclaimer

The information and opinions presented in the Journal reflect the views of the authors and not of the Journal or its Editorial Board or the Publisher. Publication does not constitute endorsement by the journal.

JIMA assumes no responsibility for the authenticity or reliability of any product, equipment, gadget or any claim by medical establishments/institutions/manufacturers or any training programme in the form of advertisements appearing in JIMA and also does not endorse or give any guarantee to such products or training programme or promote any such thing or claims made so after.

— **Hony Editor**