Mediquiz

Series - 6

Fever with rash

- 1. A 12 year old boy was admitted with fever, headache and seizures. Later, on examination, a fine morbilliform rash was found on his trunk. Which of the following is the LEAST likely cause of his presentation?
 - a. Japanese encephalitis
 - b. Scrub typhus
 - c. Dengue fever
 - d. SLE
- 2. A 32 year old man presented with high fever and unconsciousness. On examination, a macular rash was found on the trunk. Also, the following clinical finding was noted. Which is the drug of choice in this case?
 - a. Azithromycin
 - b. Doxycycline
 - c. Ceftazidime
 - d. Caspofungin
- ©Rudrajit Paul
- 3. A six year old girl presented with high fever, erythematous rash and sore mouth. On examination, large lymph nodes were found in the neck. One night, she suddenly complained of severe chest pain. What is the most probable diagnosis?
 - a. Rheumatic fever
 - b. Kawasaki disease
 - c. Infectious mononucleosis
 - d. Bubonic plague
- 4. Which of the following skin rashes have been reported in Covid-19 infection?
 - a. Exanthema
 - b. Urticariform
 - c. Varicelliform
 - d. All of the above



Rudrajit Paul Quiz Master

5. A 49 year old male patient presented with fever for three weeks and chest pain. He is known to use injectable heroin sometimes. On examination, the following rash is found:

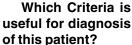

- a. Jones criteria
- b. Ghent criteria
- c. Duke criteria
- d. Hunter criteria



- 6. A 12 year old girl presented with fever and a rash. The rash was erythematous, macular and mainly found on palms and soles. In addition, there is body ache and malaise. Which of the following is the LEAST likely cause of this presentation?
 - a. Erythema multiformae
 - b. Rat bite fever
 - c. Scrub typhus
 - d. endocarditis

(Answer : next page)